https://doi.org/10.1186/s40981-021-00449-5

# Kuroki et al. JA Clinical Reports (2021) 7:49

Masahiro Kuroki<sup>1\*</sup>, Hiroto Suzuki<sup>2</sup>, Misato Kurota<sup>1</sup>, Masaki Nakane<sup>3</sup> and Kaneyuki Kawamae<sup>1</sup>

Perioperative management of a patient

undergoing resection of interleukin-6

producing pheochromocytoma

# Abstract

**Background:** Pheochromocytomas produce hormones, cytokines, and catecholamines. We report perioperative anesthetic management of a rare interleukin-6 (IL-6)-producing pheochromocytoma.

**Case presentation:** A 32-year-old female was scheduled for laparoscopic adrenalectomy for pheochromocytoma. She had a sustained high fever with elevated serum noradrenaline and IL-6 levels. The persistent high inflammatory state, followed by anemia, malnutrition, and coagulopathy, led us to prepone her date of surgery. During general anesthesia, alpha-blockers allowed hemodynamic fluctuations to be controlled. During surgery, simultaneous increases in noradrenaline and IL-6 levels were observed, which rapidly declined after tumor removal. Her postoperative course was uneventful, without pulmonary edema caused by cytokine storms.

**Conclusions:** The conventional pheochromocytoma strategy allowed surgical removal of an IL-6-producing pheochromocytoma under general anesthesia. However, management of high inflammatory states that induce anemia and coagulopathy is necessary.

Keywords: Pheochromocytoma, Interleukin-6, Inflammatory

# Background

Pheochromocytomas are rare tumors with an incidence of 2–8 per 1,000,000 [1]. Pheochromocytomas have the unique ability to produce various hormones and cytokines as well as catecholamines [2]. Interleukin-6 (IL-6)producing pheochromocytomas reportedly cause high inflammatory states and induce coagulopathy and anemia [3]. In addition, IL-6 levels may be suppressed by non-steroidal anti-inflammatory drugs (NSAIDs) and alpha- and beta-blockers [4-6]. However, no literature describes perioperative management, including anesthesia technique and its association with IL-6related changes during surgery. This report presents the perioperative anesthetic management and the results of

\* Correspondence: m\_kuroki@med.id.yamagata-u.ac.jp

<sup>1</sup>Department of Anesthesiology, Yamagata University Hospital, 2-2-2 lida-nishi, Yamagata City, Yamagata 990-9585, Japan

Full list of author information is available at the end of the article

catecholamine and cytokine measurements of a patient with a pheochromocytoma.

# **Case presentation**

A 32-year-old, 70 kg, 155 cm female presented with a one-month history of fever, which she treated like a common cold. Her fever did not improve. Further examination showed elevated blood and urinary noradrenaline levels. We additionally noted increased uptake of iodine-123-metaiodobenzylguanidine in the left adrenal glands, leading to the diagnosis of pheochromocytoma.

On admission, she presented with a headache and general malaise. Her blood pressure (BP) was 126/76 mmHg, heart rate (HR) was 113 beats/min, and body temperature (BT) was 38.5 °C. Chest radiography results were unremarkable. Transthoracic echocardiography revealed no left ventricular hypertrophy. Magnetic resonance imaging revealed a 70-mm left adrenal gland mass. Laboratory tests revealed a high inflammatory state with

© The Author(s). 2021 **Open Access** This article is licensed under a Creative Commons Attribution 4.0 International License, which permits use, sharing, adaptation, distribution and reproduction in any medium or format, as long as you give appropriate credit to the original author(s) and the source, provide a link to the Creative Commons licence, and indicate if changes were made. The images or other third party material in this article are included in the article's Creative Commons licence, unless indicated otherwise in a credit line to the material. If material is not included in the article's Creative Commons licence and your intended use is not permitted by statutory regulation or exceeds the permitted use, you will need to obtain permission directly from the copyright holder. To view a copy of this licence, visit http://creativecommons.org/licenses/by/4.0/.





the following results: a white blood cell count of 12,400/ µl; C-reactive protein (CRP) levels at 27.9 mg/dL; anemia, coagulopathy, and malnutrition, with hemoglobin at 8.9 g/dl; а prothrombin timeinternational normalized ratio (PT-INR) of 1.49; and albumin levels at 2.1 g/dL. For catecholamines, there was a significant increase in serum noradrenaline (2.5 ng/ml [normal range 0.15–0.57]). Serum adrenaline (< 0.01 ng/ mL) and dopamine levels (0.04 ng/mL) were almost normal. In addition, serum IL-6 (78.8 pg/mL [normal range < 4]) was elevated, while IL-1 $\beta$  (10 pg/mL) and tumor necrosis factor-alpha (TNF- $\alpha$ ; 1.17 pg/mL) levels were normal, which led us to diagnose an IL-6-producing pheochromocytoma. Laparoscopic left adrenal tumor resection was subsequently scheduled (Table 1).

After admission, oral loxoprofen administration was started to control systemic inflammation. We also initiated oral doxazosin, a common preoperative treatment for pheochromocytoma. The surgery was scheduled to take place after approximately 2 months to allow for incremental increases of the doxazosin dose. However, her persistently high inflammatory markers, anemia, malnutrition, and coagulopathy, led us to prepone her surgery. The dosage of doxazosin peaked at 12 mg. We did not reach 16 mg, as initially planned, because there were only 17 days before surgery. Anemia due to continued systemic inflammation was also prominent, and two units of packed red blood cells were administered daily starting 5 days before surgery (Fig. 1).

Her BP was 111/68 mmHg on the day of surgery, HR was 95 beats/min, without arrhythmias, and BT was 37.0 °C. General anesthesia was performed, and an erector spinae plane block was used for perioperative analgesia. Epidural anesthesia was not performed because of coagulopathy. In addition to the standard monitors, an arterial catheter was placed in the radial artery. General anesthesia was induced with target-controlled infusion (TCI) of an effect-site propofol concentration set at  $4.0 \,\mu$ g/ml, remifentanil  $0.4 \,\mu$ g/kg/min, and rocuronium 50 mg. There were no hemodynamic fluctuations after tracheal intubation. Her BP surged to 146/79 mmHg when she was placed in a head-down position to insert the central venous catheter into the right internal jugular

vein. Consequently, phentolamine (2 mg) was immediately administered. Flurbiprofen (50 mg) was administered before the start of surgery. After the start of pneumoperitoneum, the infusion rate of remifentanil was increased to  $1.0-1.7 \,\mu\text{g/kg/min}$ , with 1 mg of phentolamine administered as appropriate. Meanwhile, her systolic BP was kept around 140 mmHg. During direct tumor manipulation, an increase in BP of 150/70 mmHg and tachycardia of 115 beats/min were observed, which required a bolus infusion of phentolamine (2 mg) for a total of 12 mg. Beta-blocker administration and continuous infusion of phentolamine were not necessary to control hemodynamic fluctuations. After tumor removal, the surgery was completed with a continuous infusion of noradrenaline  $0.05-0.1 \,\mu g/kg/min$ . During the operation, the patient's BT rose to 38.2 °C without a warmer and

quickly dropped to 37 °C postoperatively. The duration of surgery and anesthesia time were 232 min and 361 min, respectively, with a volume of infusion of 2,200 mL, a blood loss of 50 mL, and a urine output of 1,450 mL (Fig. 2).

Postoperatively, she was transferred to the intensive care unit, and a continuous infusion of  $0.05 \,\mu$ g/kg/min noradrenaline was administered. This was eventually discontinued, and the patient moved to the general ward the next day. On postoperative day (POD) 1, chest radiography was normal without any findings of vascular hyperpermeability. Laboratory tests showed improved inflammatory markers. Further, her noradrenaline and IL-6 levels decreased, which normalized by POD7 (Table 1). The patient was discharged with an uneventful postoperative course on POD8.

# Discussion

We performed perioperative and anesthetic management for a patient with an IL-6-producing pheochromocytoma. In general, preoperative management of patients with pheochromocytoma includes alpha-blockers, and it has been shown to reduce perioperative mortality from 13-45% to 0-3% [7]. Our patient's dose of doxazosin could not be increased to the planned 16 mg/day when her surgery date was moved up. Alpha-blocker therapy was continued for 17 days right up to the day before

 Table 1 Laboratory data pre-and post-operation

	Pre-operation	Post-operation day1	Post-operation day7	Normal values
WBC (/µl)	12400	8660	5320	3300-8600
CRP (mg/dl)	27.88	11.05	0.4	< 0.14
IL-6 (pg/ml)	78.8	17.1	1.9	< 4
Adrenaline (ng/ml)	< 0.01	< 0.01	< 0.01	< 0.017
Noradrenaline (ng/ml)	2.5	0.85	0.18	0.15-0.57
Dopamine (ng/ml)	0.04	0.03	< 0.02	< 0.03

WBC white blood cell, CRP C-reactive protein, IL-6 interleukin-6

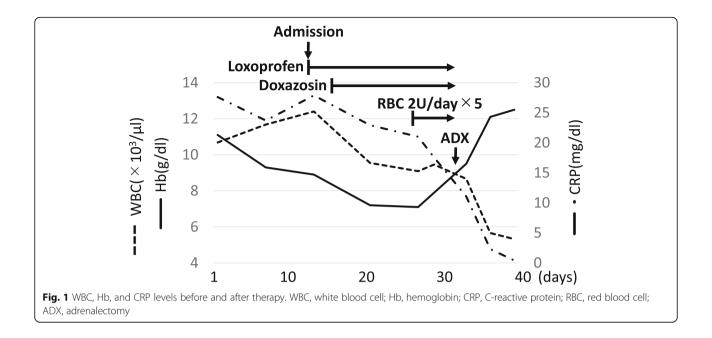

surgery. Generally, 7–14 days are recommended to prevent a hypertensive crisis caused by a catecholamine surge from the tumor [1]. Furthermore, intraoperative complications are reportedly rare after 10 days of the preoperative administration of alpha-blockers [8]. In addition, given that all the Roizen criteria for judging alpha-blocker efficacy were met in this case [9], the timing of the surgery was believed appropriate. In fact, only bolus infusions of phentolamine were necessary to allow

the operation to be completed without a hypertensive crisis.

For patients with IL-6-producing pheochromocytoma, the preoperative administration of NSAIDs and alphaand beta-blockers reportedly improves inflammation by decreasing or normalizing serum IL-6 levels [4, 5]. Although our patient's inflammatory markers were reduced somewhat, a high inflammatory state with anemia, coagulopathy, and malnutrition remained and

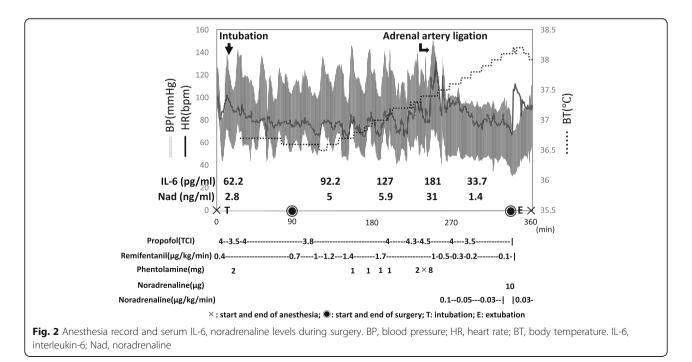

continued to progress. These symptoms and the patient's complaints of general malaise resulted in an earlier surgery. These are not found in pheochromocytomas that produce only catecholamines and appear to be specific to IL-6-producing pheochromocytomas. IL-6 induces hepcidin and causes secondary anemia, promoting CRP production and inhibiting albumin production [10, 11]. It also increases the expression of monocyte tissue factors, resulting in coagulopathy [12, 13]. Therefore, although it has been reported that epidural anesthesia reduces postoperative complications in adrenalectomy, it could not be performed in this case [14].

We used propofol as an anesthetic agent. It has been reported that intraoperative serum IL-6 levels were lower in general anesthesia compared with desflurane [15]. Moreover, it suppressed the release of inflammatory cytokines by lipopolysaccharides [16]; hence, propofol was selected in this case. However, the effect on IL-6 released directly from tumors is unknown, and its role as an anti-inflammatory agent is unclear. In addition, D2 dopamine receptor antagonists used as antiemetics, such as metoclopramide and droperidol, release catecholamines from pheochromocytoma [17]. Although it is unclear whether IL-6 is released simultaneously with catecholamines, in this case, these drugs should be avoided. Propofol is associated with a lower frequency of postoperative nausea and vomiting (PONV) than inhalational anesthetics [18]. For that reason, it was chosen as the anesthetic agent. In fact, there was no PONV in our patient. Finally, flurbiprofen was administered before the start of surgery, hoping that it would have an antiinflammatory effect. However, it failed to suppress the increase in body temperature in this case.

In summary, we conducted the perioperative anesthetic management of a patient with an IL-6producing pheochromocytoma. Anesthesia can be completed using the same management course as conventional pheochromocytoma; however, individual management, including early surgery, anemia, and coagulopathy, is necessary. In addition, intraoperative measurement of catecholamines and cytokines indicated that IL-6 was produced by the tumor.

#### Abbreviations

IL-6: Interleukin-6; NSAIDs: Non-steroidal anti-inflammatory drugs; BP: Blood pressure; HR: Heart rate; BT: Body temperature; CRP: C-reactive protein; PT-INR: Prothrombin time-international normalized ratio; TNF-a: Tumor necrosis factor-alpha; TCI: Target-controlled infusion; POD: Postoperative day; PONV: Postoperative nausea and vomiting

#### Acknowledgements

We would like to thank Editage (www.editage.com) for English language editing.

## Authors' contributions

MK and MK performed anesthetic management of the patient. MK collected the patient data and wrote the manuscript. HS, MN, and KK revised the manuscript. All authors read and approved the final manuscript.

### **Funding** Not applicable

. .

# Availability of data and materials

Data relevant to this case report are not available for public access because of patient privacy concerns.

# Declarations

# Ethics approval and consent to participate

This case report was approved by the ethics board of Yamagata University Hospital, and written informed consent was obtained from the patient.

#### Consent for publication

Written informed consent was obtained from the patient.

### **Competing interests**

The authors declare no competing interests.

#### Author details

<sup>1</sup>Department of Anesthesiology, Yamagata University Hospital, 2-2-2 lida-nishi, Yamagata City, Yamagata 990-9585, Japan. <sup>2</sup>Critical Care Center, Yamagata University Hospital, 2-2-2 lida-nishi, Yamagata City, Yamagata 990-9585, Japan. <sup>3</sup>Department of Emergency and Critical Care Medicine, Yamagata University Hospital, 2-2-2 lida-nishi, Yamagata City, Yamagata 990-9585, Japan.

### Received: 7 May 2021 Revised: 28 May 2021 Accepted: 1 June 2021 Published online: 11 June 2021

#### References

- Reisch N, Peczkowska M, Januszewicz A, Neumann HP. Pheochromocytoma: presentation, diagnosis and treatment. J Hypertens. 2006;24(12):2331–9. https://doi.org/10.1097/01.hjh.0000251887.01885.54.
- Bouloux PG, Fakeeh M. Investigation of phaeochromocytoma. Clin Endocrinol. 1995;43(6):657–64. https://doi.org/10.1111/j.1365-2265.1995. tb00531.x.
- Kang JM, Lee WJ, Kim WB, Kim TY, Koh JM, Hong SJ, et al. Systemic inflammatory syndrome and hepatic inflammatory cell infiltration caused by an interleukin-6 producing pheochromocytoma. Endocr J. 2005;52(2):193–8. https://doi.org/10.1507/endocrj.52.193.
- Shimizu C, Kubo M, Takano K, Takano A, Kijima H, Saji H, et al. Interleukin-6(IL-6) producing phaeochromocytoma: direct IL-6 suppression by nonsteroidal anti-inflammatory drugs. Clin Endocrinol. 2001;54(3):405–10. https://doi.org/10.1046/j.1365-2265.2001.01082.x.
- Yarman S, Soyluk O, Altunoglu E, Tanakol R. Interleukin-6-producing pheochromocytoma presenting with fever of unknown origin. Clinics (Sao Paulo). 2011;66(10):1843–5. https://doi.org/10.1590/S1807-59322011001 000028.
- Salahuddin A, Rohr-Kirchgraber T, Shekar R, West B, Loewenstein J. Interleukin-6 in the fever and multiorgan crisis of pheochromocytoma. Scand J Infect Dis. 1997;29(6):640–2. https://doi.org/10.3109/0036554970903 5914.
- Azadeh N, Ramakrishna H, Bhatia NL, Charles JC, Mookadam F. Therapeutic goals in patients with pheochromocytoma: a guide to perioperative management. Ir J Med Sci. 2016;185(1):43–9. https://doi.org/10.1007/s11845-015-1383-5.
- Scholten A, Cisco RM, Vriens MR, Cohen JK, Mitmaker EJ, Liu C, et al. Pheochromocytoma crisis is not a surgical emergency. J Clin Endocrinol Metab. 2013;98(2):581–91. https://doi.org/10.1210/jc.2012-3020.
- Roizen MF, Hunt TK, Beaupre PN, Kremer P, Firmin R, Chang CN, et al. The effect of alpha-adrenergic blockade on cardiac performance and tissue oxygen delivery during excision of pheochromocytoma. Surgery. 1983;94(6): 941–5.
- Nemeth E, Rivera S, Gabayan V, Keller C, Taudorf S, Pedersen BK, et al. IL-6 mediates hypoferremia of inflammation by inducing the synthesis of the iron regulatory hormone hepcidin. J Clin Invest. 2004;113(9):1271–6. https:// doi.org/10.1172/JCI200420945.
- Heinrich PC, Castell JV, Andus T. Interleukin-6 and the acute phase response. Biochem J. 1990;265(3):621–36. https://doi.org/10.1042/bj2650621.

- Neumann FJ, Ott I, Marx N, Luther T, Kenngott S, Gawaz M, et al. Effect of human recombinant interleukin-6 and interleukin-8 on monocyte procoagulant. ActivityArterioscler Thromb Vasc Biol. 1997;17(12):3399–405. https://doi.org/10.1161/01.ATV.17.12.3399.
- Wolberg AS, Mast AE. Tissue factor and factor VIIa hemostasis and beyond. Thromb Res. 2012;129:S1–4. https://doi.org/10.1016/j.thromres.2012. 02.017.
- Li N, Kong H, Li SL, Zhu SN, Wang DX. Combined epidural-general anesthesia was associated with lower risk of postoperative complications in patients undergoing open abdominal surgery for pheochromocytoma: a retrospective cohort study. PLoS One. 2018;13(2):e0192924. https://doi.org/1 0.1371/journal.pone.0192924.
- Roh GU, Song Y, Park J, Ki YM, Han DW. Effects of propofol on the inflammatory response during robot-assisted laparoscopic radical prostatectomy: a prospective randomized controlled study. Sci Rep. 2019; 9(1):5242. https://doi.org/10.1038/s41598-019-41708-x.
- Chen RM, Chen TG, Chen TL, Lin LL, Chang CC, Chang HC, et al. Antiinflammatory and antioxidative effects of propofol on lipopolysaccharideactivated macrophages. Ann N Y Acad Sci. 2005;1042(1):262–71. https://doi. org/10.1196/annals.1338.030.
- Cornu E, Motiejunaite J, Belmihoub I, Vidal-Petiot E, Mirabel M, Amar L. Acute stress cardiomyopathy: heart of pheochromocytoma. Ann Endocrinol (Paris). 2020;18:30046–9.
- Schrag S, Pradelli L, Alsaleh AJO, Bellone M, Ghetti G, Chung TL, et al. Propofol vs. inhalational agents to maintain general anaesthesia in ambulatory and in-patient surgery: a systematic review and meta-analysis. BMC Anesthesiol. 2018;18:162.

# **Publisher's Note**

Springer Nature remains neutral with regard to jurisdictional claims in published maps and institutional affiliations.

# Submit your manuscript to a SpringerOpen<sup>®</sup> journal and benefit from:

- Convenient online submission
- ► Rigorous peer review
- Open access: articles freely available online
- ► High visibility within the field
- Retaining the copyright to your article

Submit your next manuscript at **>** springeropen.com