LETTER TO THE EDITOR

Open Access

A case of shock after 10 days systemic corticosteroid therapy for COVID-19

Keiko Uemura, Satoki Inoue^{*} and Masahiko Kawaguchi

To the Editor,

Systemic corticosteroids are recommended for the treatment of lung injury in patients with severe and critical coronavirus disease 2019 (COVID-19) [1, 2]. We encountered a case of shock after the completion of systemic corticosteroid therapy for COVID-19.

A 79-year-old male patient with hypertension was admitted to the intensive care unit (ICU) with lung injury related to the severe acute respiratory syndrome coronavirus 2 (SARS-CoV-2) infection. Hypertension was treated with amlodipine 5 mg/ day. But, his physical status had been good, and he had been attending the gym three times per week until he became sick. Immediately after admission, his trachea was intubated and his lungs were mechanically ventilated (PEEP = $12 \text{ cmH}_2\text{O}$, driving pressure = $13 \text{ cmH}_2\text{O}$, inspiratory time = 1.5 s). Prone positioning combined with muscular relaxation for 48 h was applied. Dexamethasone 6.6 mg/ day and remdesivir 100 mg for 10 days were also administered. During prone positioning, his oxygenation improved; however, his oxygenation deteriorated again in the supine position (Fig. 1). Two days after the completion of prone positioning therapy, he was suspected to develop ventilatorassociated pneumonia (VAP), which was treated with cefepime 3 g/day (Fig. 2a). As time elapsed, his oxygenation did not show much changes, although his chest X-ray image appeared to improve (Fig. 1). Despite the suspicion of pulmonary embolism, the level of fibrin degradation product (FDP) was low, and no findings of right ventricular dysfunction were observed. After the completion of 10 days of dexamethasone therapy, steroid administration was

* Correspondence: seninoue@naramed-u.ac.jp

Department of Anesthesiology and Division of Intensive Care, Nara Medical University, 840 Shijo-cho Kashihara, Nara 634-8522, Japan



© The Author(s). 2021 **Open Access** This article is licensed under a Creative Commons Attribution 4.0 International License, which permits use, sharing, adaptation, distribution and reproduction in any medium or format, as long as you give appropriate credit to the original author(s) and the source, provide a link to the Creative Commons licence, and indicate if changes were made. The images or other third party material in this article are included in the article's Creative Commons licence, unless indicated otherwise in a credit line to the material. If material is not included in the article's Creative Commons licence and your intended use is not permitted by statutory regulation or exceeds the permitted use, you will need to obtain permission directly from the copyright holder. To view a copy of this licence, visit http://creativecommons.org/licenses/by/4.0/.

stopped without tapering or replacement. At 20 h after the cessation of dexamethasone, his blood pressure slightly decreased, which required an increment of noradrenaline infusion and fluid infusion. Over the next 12 h, we observed the hemodynamic deterioration of status and hypoglycemia (Fig. 1). Embolic complication was again ruled out with low FDP and unimpaired right ventricular function. Chest X-ray revealed right dominant pulmonary edema (Fig. 2b). Hydrocortisone 100 mg, followed by continuous infusion of 200 mg/day, was administered, after which his hemodynamics and glucose levels became stable. High PEEP (15 cmH₂O) provided a transient improvement in the oxygenation and chest X-ray image. However, he died due to progressive respiratory failure (Fig. 1).

It has been suggested that synthetic steroids can induce a persistent inhibition of the hypothalamic-pituitary-adrenal (HPA) axis, even after a short period of treatment, which is concerned about patients with COVID-19 infection who are treated with corticosteroids [3]. Moreover, clinical guidelines for critical illness-related corticosteroid insufficiency recommend that corticosteroid therapy should not be stopped abruptly because deterioration may occur due to the development of a reconstituted inflammatory response, especially in acute respiratory distress syndrome [4]. In the present case, it is reasonable to believe that the abrupt cessation of corticosteroids induced adrenal insufficiency because there was a dramatic improvement in the exacerbation of his systemic condition with the administration of hydrocortisone. Considering that the half-life of dexamethasone is 36-72 h [2], it almost satisfied the onset of a series of symptoms. Therefore, the development of a



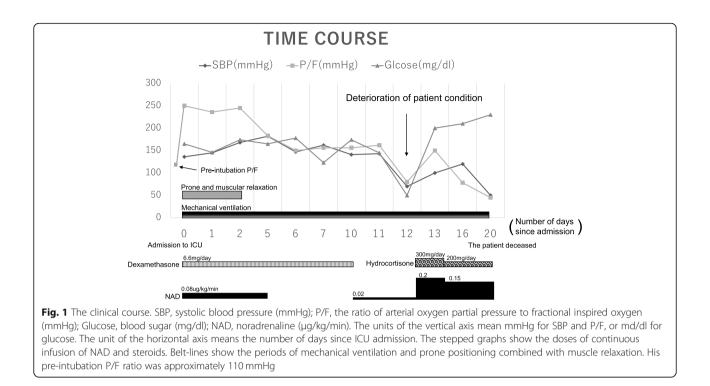

reconstituted inflammatory response might have caused the right dominant pulmonary edema. However, we did not evaluate the serum cortisol or adrenocorticotropic hormone (ACTH) levels of the patient, which is a major limitation of this case report. In conclusion, it is important to consider that 10-day dexamethasone administration might inhibit the adrenal response to stress in some patients with COVID-19 infection, even in those who were previously healthy, when dexamethasone is recognized as a routine and first-line therapy for severe to critical COVID-19 infection.

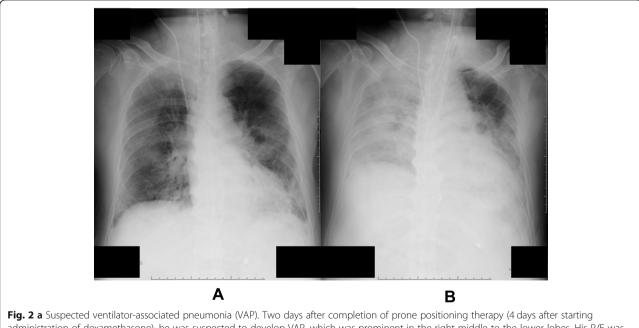

administration of dexamethasone), he was suspected to develop VAP, which was prominent in the right middle to the lower lobes. His P/F was around 150 mmHg at that time. **b** Unilateral pulmonary edema was observed in the right lung. Thirty-six hours after cessation of dexamethasone, he developed unilateral pulmonary edema. His P/F was deteriorated down to 80 mmHg

Abbreviations

COVID-19: Coronavirus disease 2019; SARS-CoV-2: Severe acute respiratory syndrome coronavirus 2; ICU: Intensive care unit; P/F: Ratio of arterial oxygen partial pressure to fractional inspired oxygen; FDP: Fibrin degradation product; VAP: Ventilator-associated pneumonia; PEEP: Positive end-expiratory pressure; HPA: Hypothalamic–pituitary–adrenal; ACTH: Adrenocorticotropic hormone

Acknowledgements

Not applicable

Authors' contributions

KU and SI collected, analyzed, and interpreted the patient data regarding the postoperative course. SI was a major contributor in writing the manuscript. MK reviewed and edited the manuscript. All authors read and approved the final manuscript.

Funding

This study was supported only by departmental funding from our institution.

Availability of data and materials

Not applicable.

Ethics approval and consent to participate Not applicable.

Consent for publication

Consent to publish was obtained from one next of kin.

Competing interests

The authors declare having no competing interests.

Received: 10 November 2020 Revised: 19 December 2020 Accepted: 27 December 2020 Published online: 08 January 2021

References

- Corticosteroids for COVID-19. 2020. https://www.who.int/publications/i/ item/WHO-2019-nCoV-Corticosteroids-2020.1. Accessed 2 Sept 2020.
- Corticosteroids. COVID-19 treatment guidelines. 2020. https://www.covid1 9treatmentguidelines.nih.gov/immune-based-therapy/immunomodulators/ corticosteroids/. Accessed 27 Aug 2020.
- Berton AM, Prencipe N, Giordano R, Ghigo E, Grottoli S. Systemic steroids in patients with COVID-19: pros and contras, an endocrinological point of view. J Endocrinol Invest. 2020. https://doi.org/10.1007/s40618-020-01325-2.
- Annane D, Pastores SM, Rochwerg B, Arlt W, Balk RA, Beishuizen A, et al. Guidelines for the Diagnosis and Management of Critical Illness-Related Corticosteroid Insufficiency (CIRCI) in critically ill patients (part I): Society of Critical Care Medicine (SCCM) and European Society of Intensive Care Medicine (ESICM) 2017. Crit Care Med. 2017;45:2078–88.

Publisher's Note

Springer Nature remains neutral with regard to jurisdictional claims in published maps and institutional affiliations.

Submit your manuscript to a SpringerOpen[®] journal and benefit from:

- Convenient online submission
- ► Rigorous peer review
- Open access: articles freely available online
- ► High visibility within the field
- Retaining the copyright to your article

Submit your next manuscript at **>** springeropen.com